

Cutaneous Perivascular Epithelioid Cell Tumor of Gynecologic Origin Metastatic to Skin, Lung, Stomach, and Brain

To the Editor:

Regarding the first case report recently published by Navale et al¹ about a skin perivascular epithelioid cell tumor (PEComa) with focal melanin pigmentation, we wish to present

another exceptional case of a malignant uterine PEComa metastatic to skin and lung, gastric lymph-vascular invasion, and brain dissemination, which was also initially misdiagnosed as skin melanoma because of the presence of epithelioid features and the expression of some melanocytic markers.

Our patient was a 62-year-old woman, who presented with abnormal uterine bleeding that prompted hysterectomy 3 years ago. An extrahospital pathology report on the surgical specimen revealed a lesion compatible with a uterine leiomyosarcoma that was managed with adjuvant radiotherapy. At the 2-year clinical follow-up, the patient presented with a mass on the posterior region of the neck,

which required undergoing surgical excision. The pathology study features were compatible with a malignant melanoma. Other reassessment and follow-up studies evidenced a compromise of the lung, with histopathological diagnosis of metastatic melanoma. A year ago, the patient presented with a new pigmented lesion on the right cheek. Once again, the biopsy study revealed a melanoma.

This case was referred to our institution, and a reassessment of all lesions was conducted. The histopathological examination from the uterus, skin, and lung (Figs. 1A–C) revealed the same tumor which was characterized by nests and occasionally fascicles of epithelioid cells with characteristically

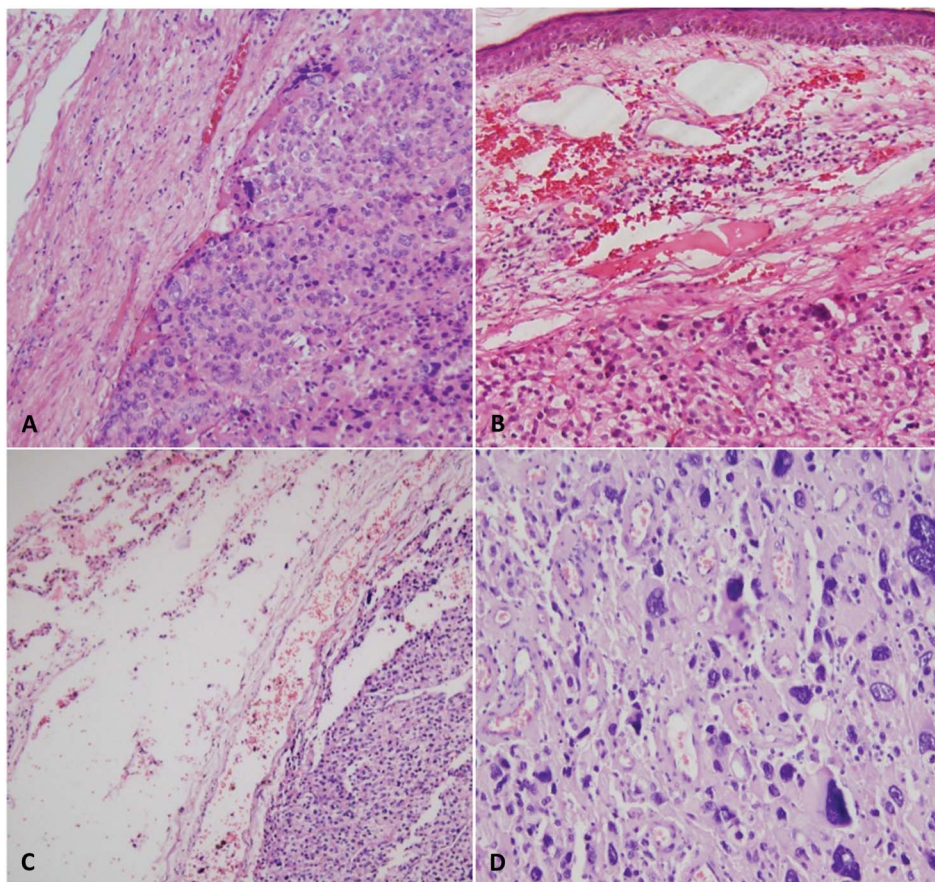

FIGURE 1. Presence of the same tumor in (A) uterus, (B) skin, (C) lung, and (D) brain. The tumor is characterized by a malignant epithelioid tumor with nests. High-magnification view of cells with uniform nuclei, higher grade nuclei, and nuclear pleomorphism. In skin (B), the nests of epithelioid cells have cleared-out cytoplasm.

The authors declare no conflicts of interest.